



Available at www.esic.nic.in
Official Publication of Official Medical Publication
Employees state Insurance Corporation, New Delhi, India



CLINICAL QUIZ - 1

**Sahu Vaibhav
Lakhwani OP**

Case History

A 50 year-old lady presented to us with 2-year history of progressive pain and weakness left shoulder. Pain is not associated with radiation. She does not has any neurovascular deficit. Pain partially relieved with analgesic. She had no other complaints.

On examination, significant finding include diffuse swelling left shoulder, tenderness present, crepitus present on movements. Active movement of

Radiogram Left Shoulder



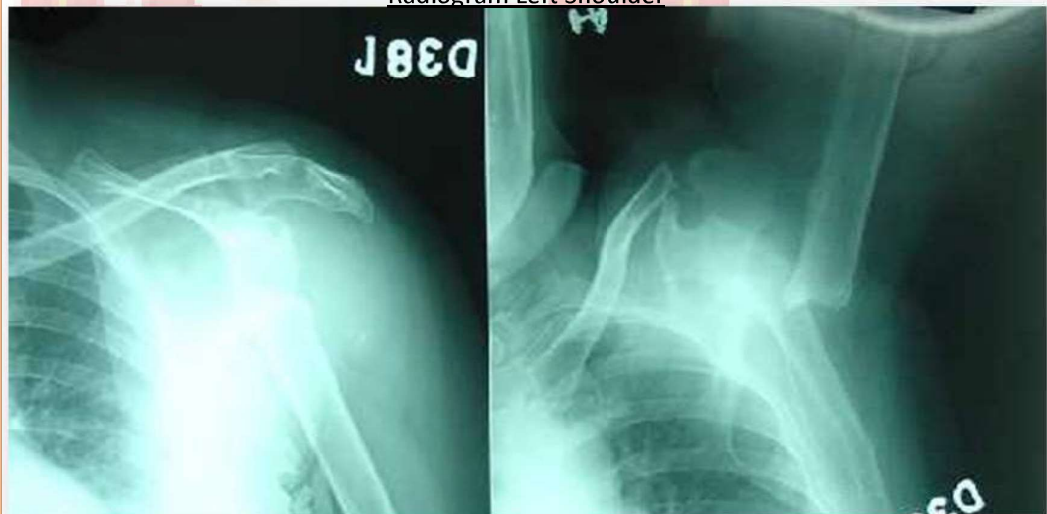

**ESI PGIMSR,
ESI Hospital,
Basaidarapur
New Delhi
110015**

shoulder restricted. Radiograph of his left shoulder and upper arm was taken and shown above. **Discuss the most probable diagnosis and management.**

Response Form

Name:.....Designation.....

Institution.....

Contact address email

.....

Send to e mail – esicmedicaljournal@gmail.com